

FIG. 1

2/17

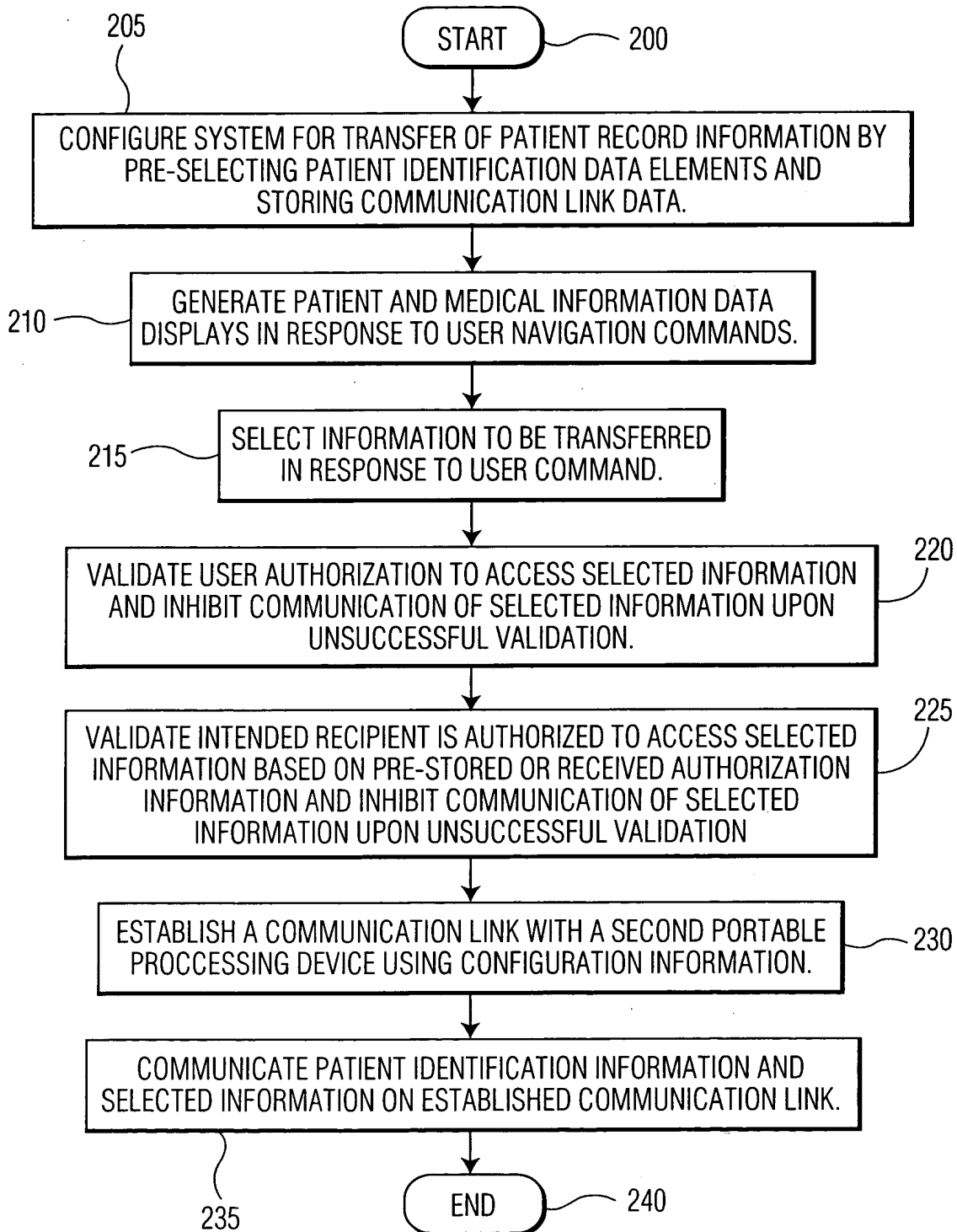

FIG. 2

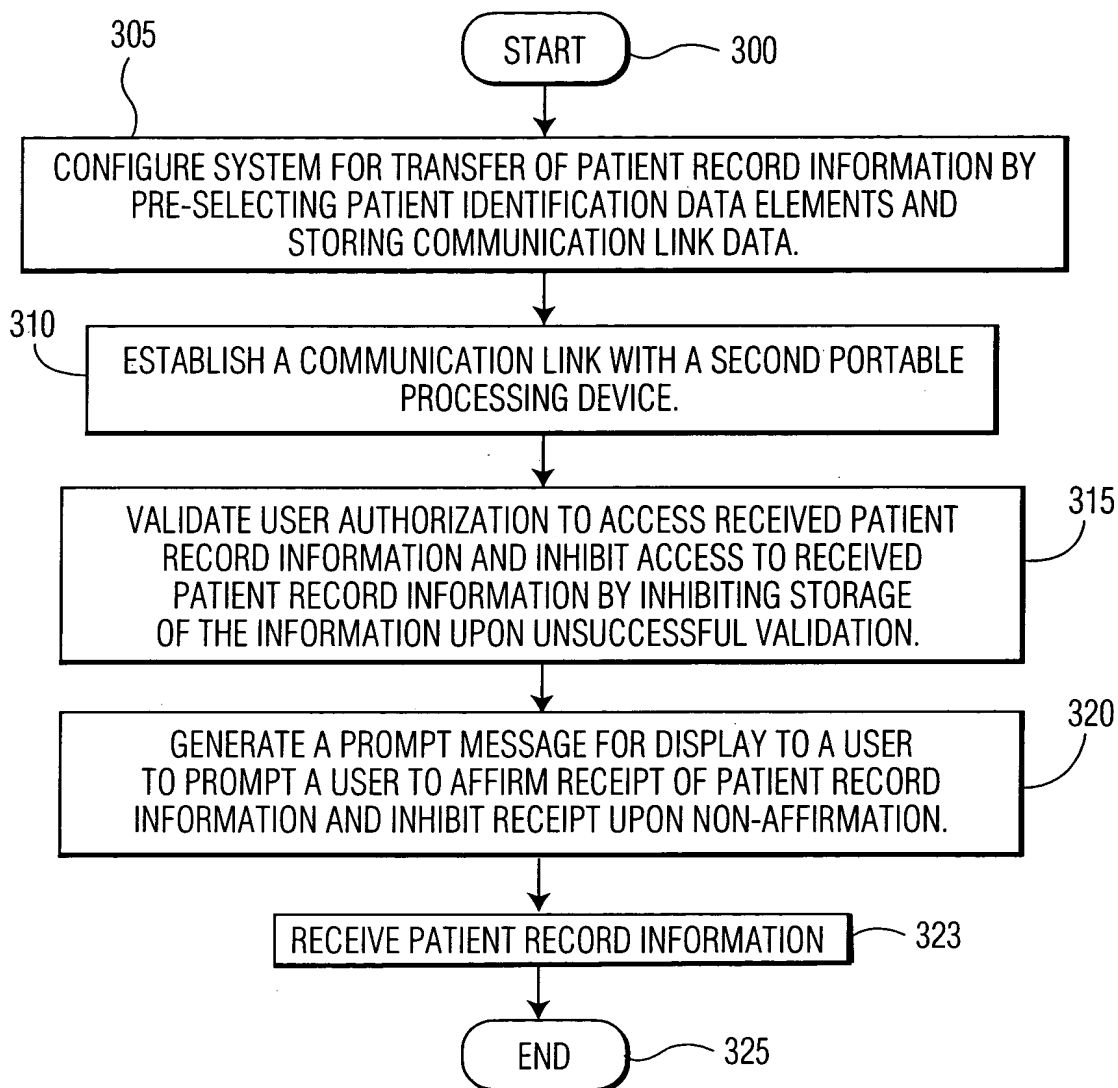

FIG. 3

4/17

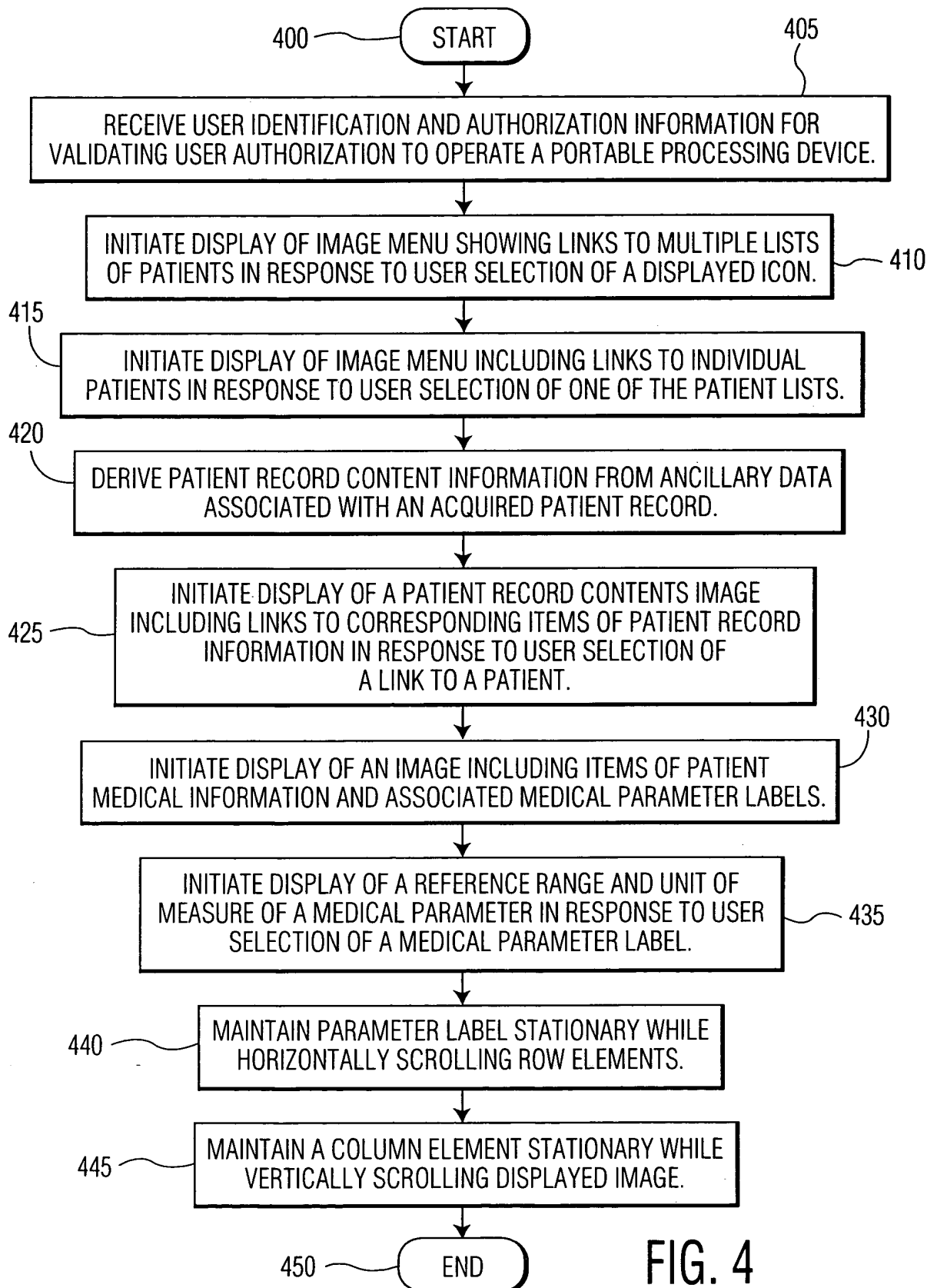

FIG. 4

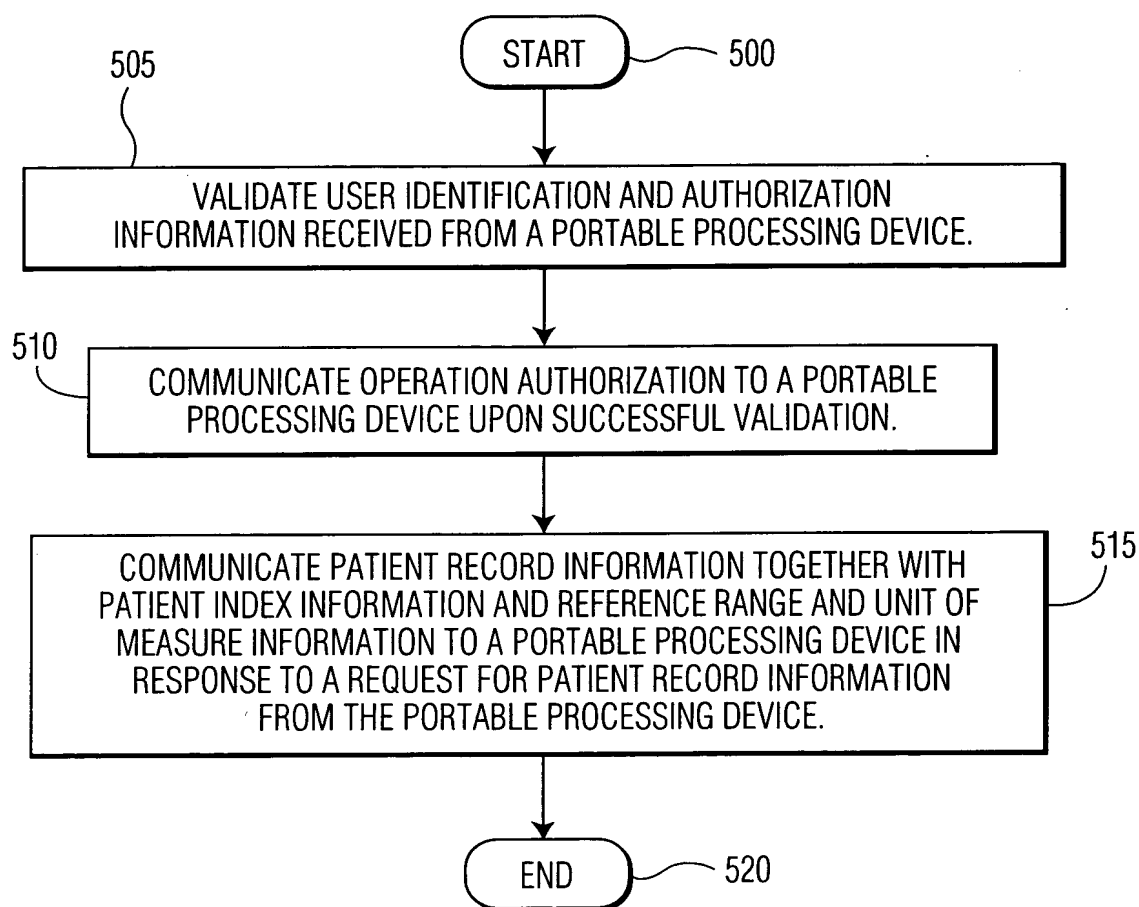

FIG. 5

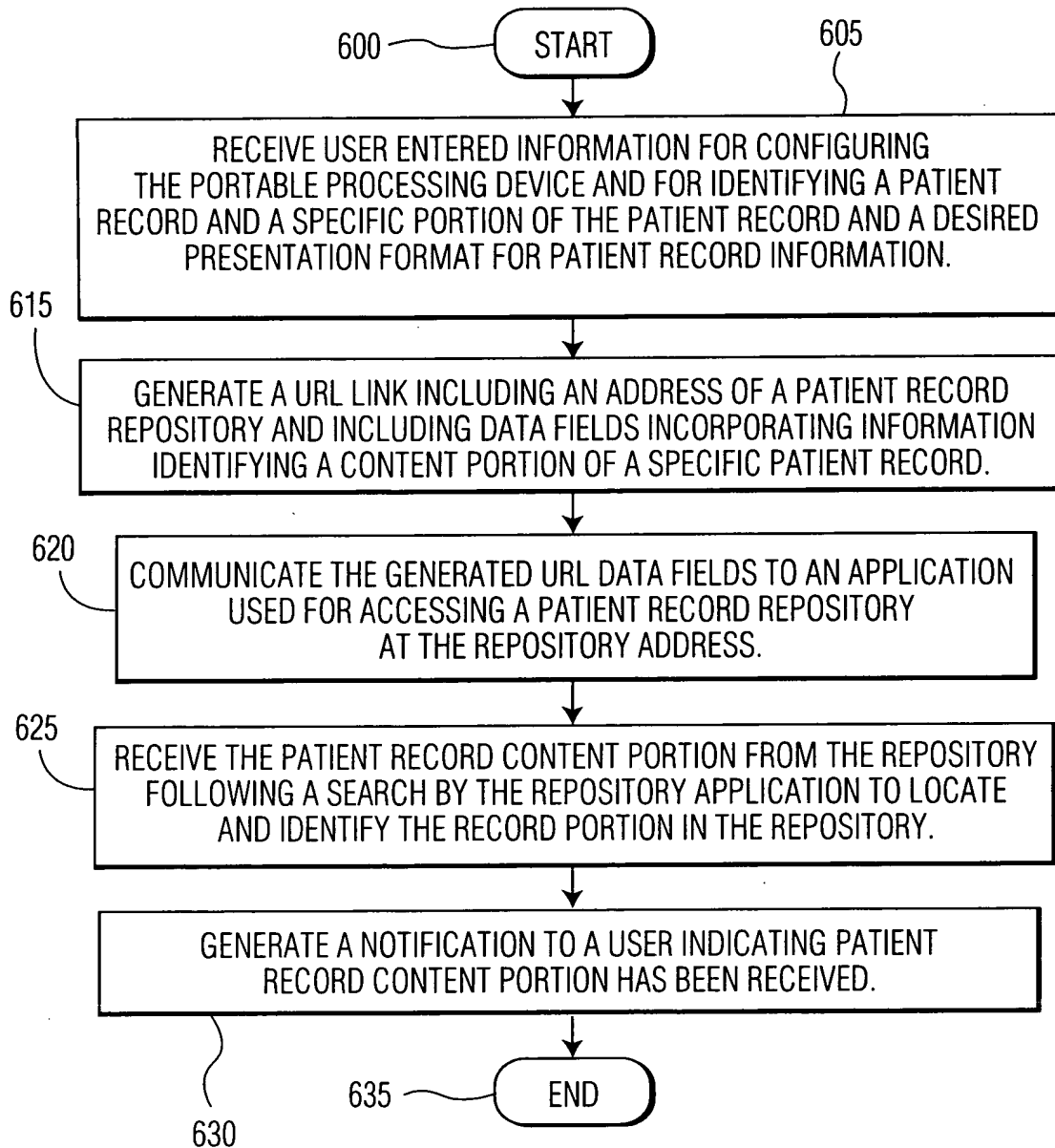

FIG. 6

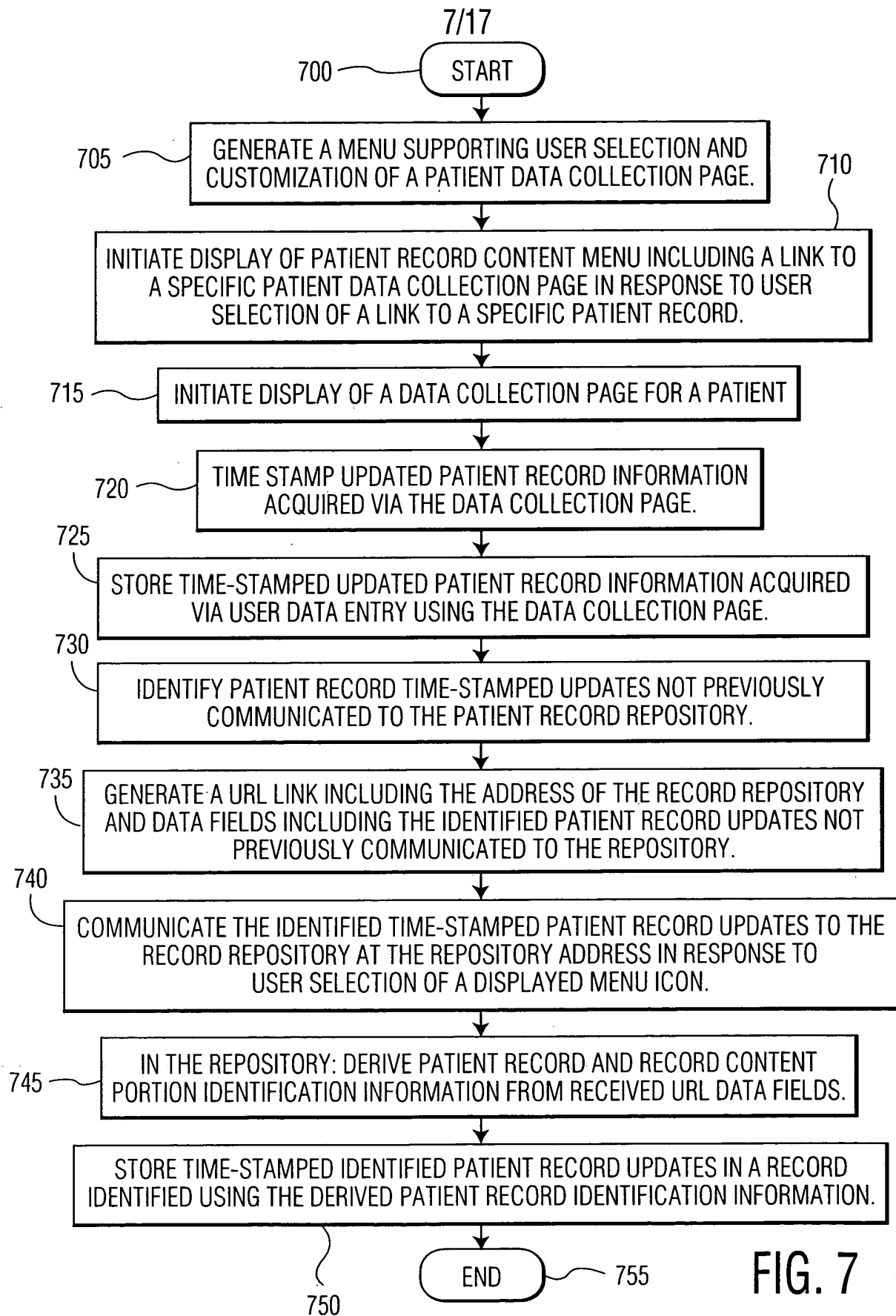

FIG. 7

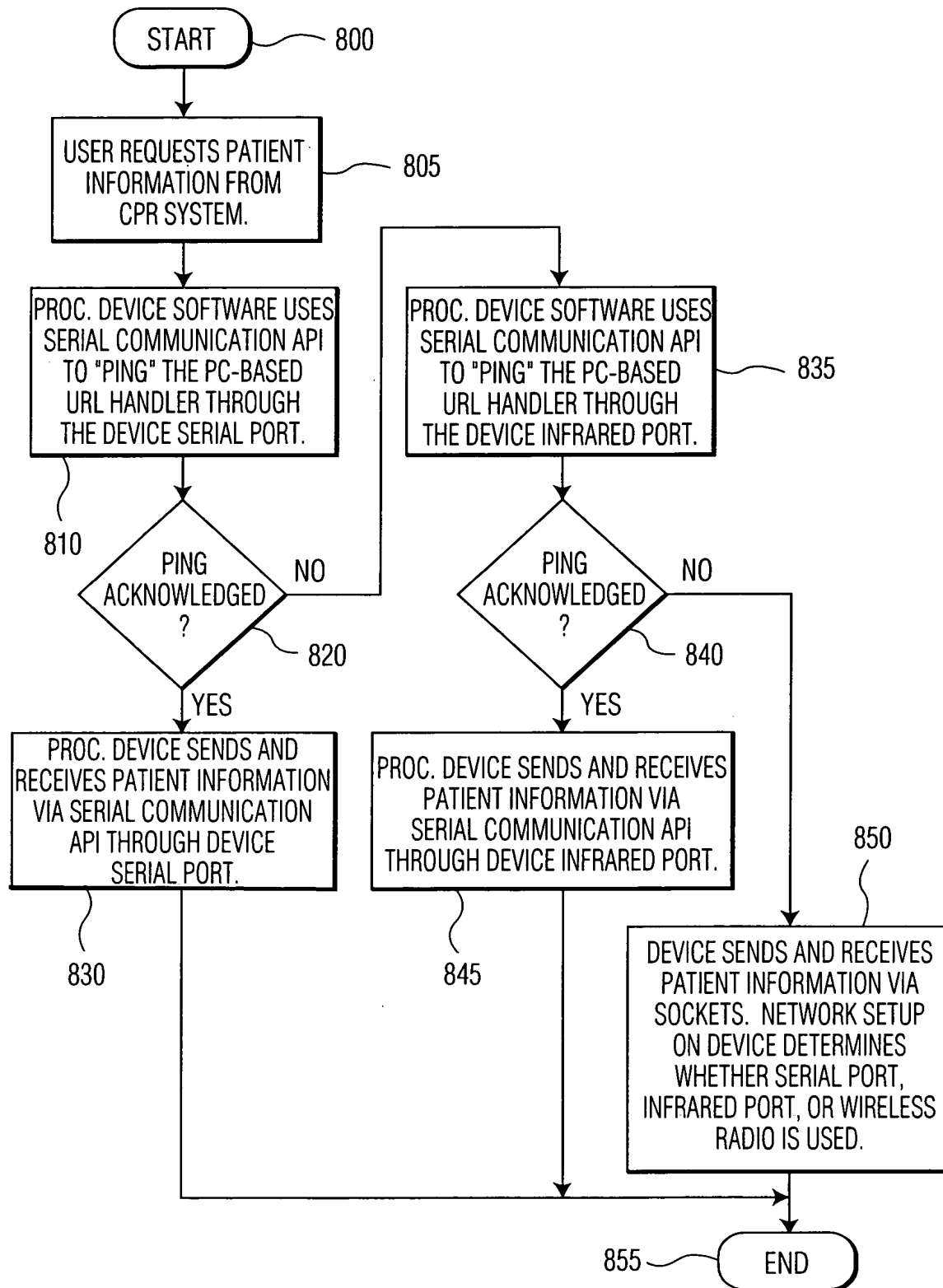

FIG. 8B

9/17

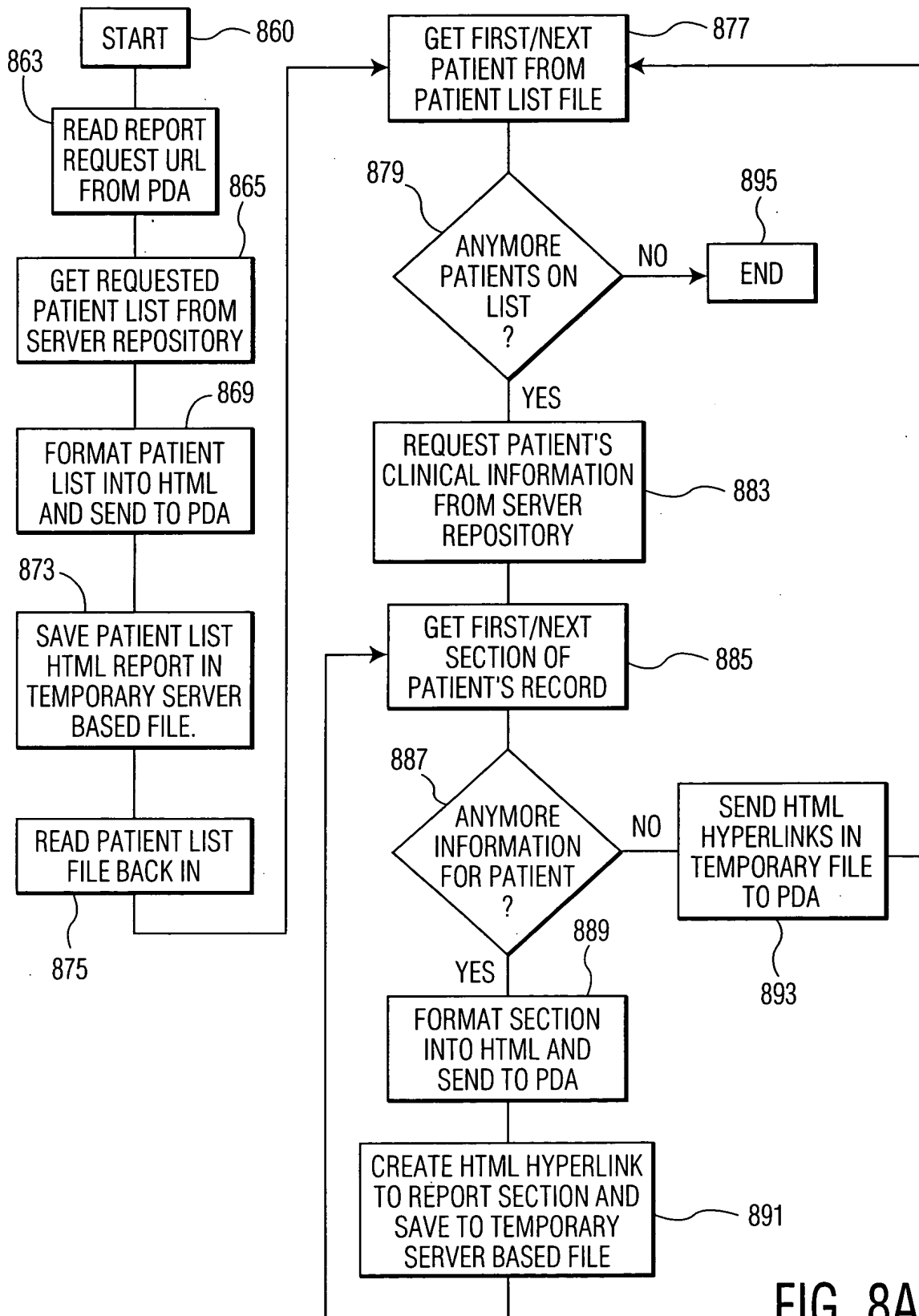

FIG. 8A



11/17

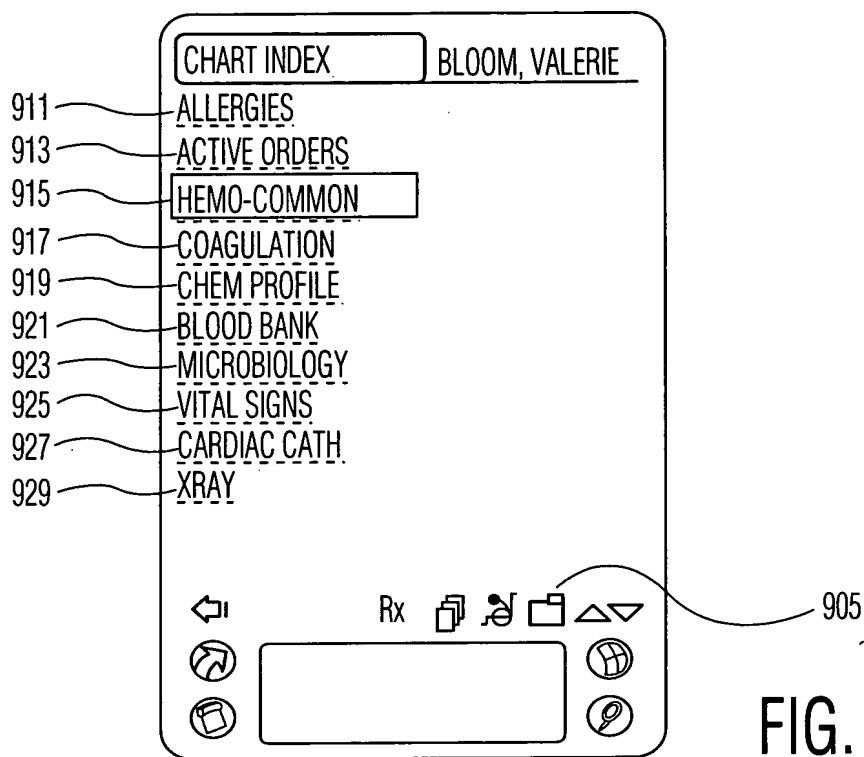

FIG. 11

HEMO-COMMON BLOOM, VALERIE

| | 10 FEB 00 06:00 | 09 FEB 00 06:24 |
|-----------|--------------------|--------------------|
| 930 WBC | 8.8 | 8.3 |
| RBC | 4.37L | 4.43L |
| HGB | 13.1L | 13.4L |
| HCT | 38.7L | 39.8L |
| MCV | 88.5 | 89.7 |
| MCH | 30.1 | 30.3 |
| MCHC | 34.8 | 33.8 |
| RDW | 12.4 | 12.6 |
| PLATELETS | 166 | 160 |
| MPV | 9.4 | 9.0 |

Rx [Navigation Icons]

FIG. 12

12/17

933 CT SCANS PARSON, CLEME
06 APR 95 CT CHEST W/IV CONTRAST
14:18
28 MAR 95 CT MAXI-FACIAL W/O IV
12:18 CONTRAST
935 NUCLEAR MEDICINE
06 APR 95 LUNG PERFUSION SCAN
14:59
937 SPECIAL PROCEDURES
27 MAR 00 PERCUT PLACEMENT OF GASTRO
TUBE
27 MAR 00 PERCUT PLACEMENT OF GASTRO
00:00 TUBE

← → Rx [] [] [] [] [] []
[] [] [] [] [] []

FIG. 13

939 TEXT REPORT PARSON, CLEME
CT CHEST W/IV CONTRAST
APR 06, 1995 14:18
HIGH RESOLUTION CT OF THE CHEST WITH
INTRAVENOUS CONTRAST 06 APR 95 1357
HOURS WITHOUT COMPARISON: HISTORY:
CYSTIC FIBROSIS: PREOPERATIVE
EVALUATION FOR LUNG TRANSPLANT THE
COMPARISON FILMS ARE NOT AVAILABLE AT
THIS TIME, FINDINGS: 1. THERE IS
EXTENSIVE SACULAR BRONCHIECTASIS SEEN
THROUGHOUT BOTH LUNGS, PREDOMINANTLY
IN THE CENTRAL REGIONS AND UPPER LOBES.

← → Rx [] [] [] [] [] []
[] [] [] [] [] []

FIG. 14

13/17

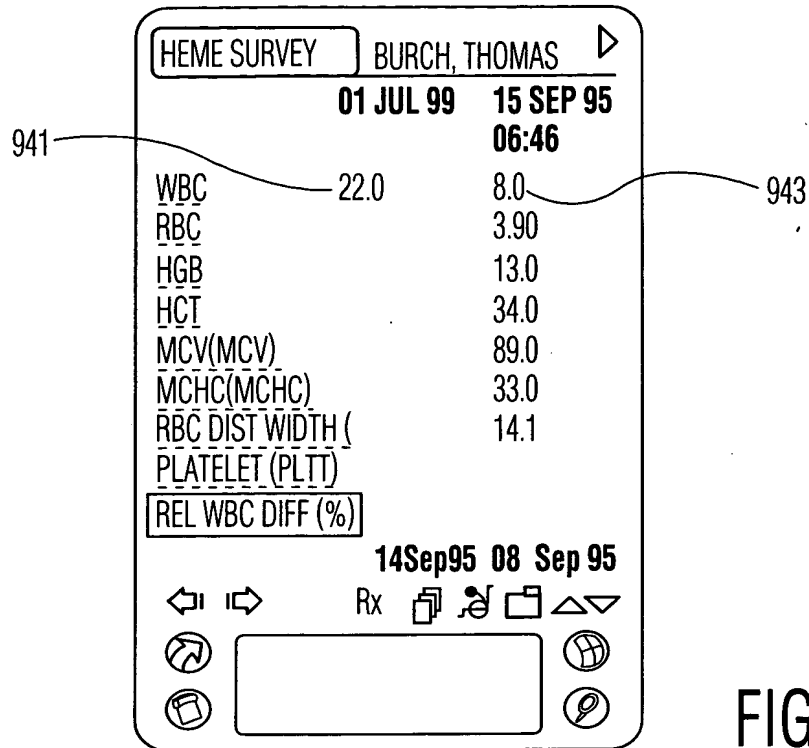

FIG. 15

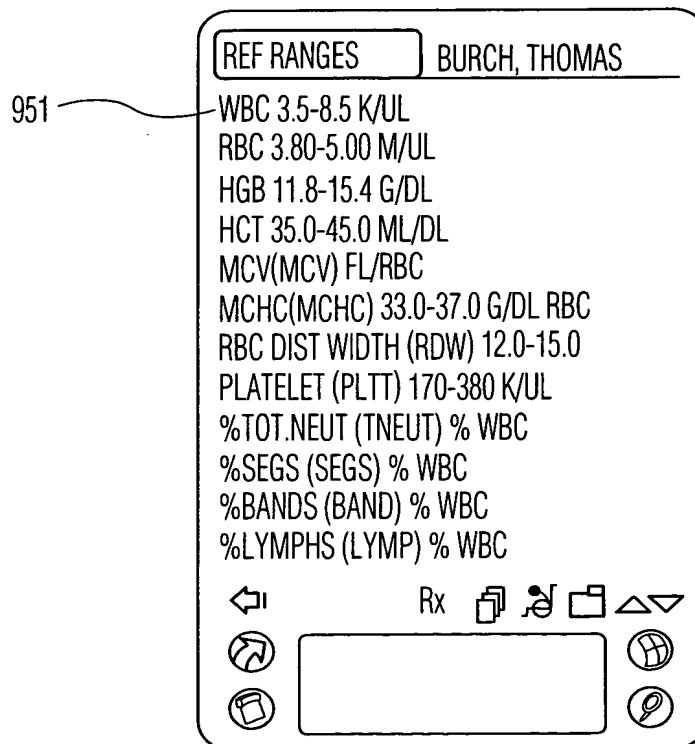

FIG. 16

961

| EDIT | GET REPORT | OPTIONS |
|--------------------|--------------------|---------|
| NAM | LAST SCHEDULED | ✓S |
| BLOC | UP-TO-THE-MINUTE | ✓U |
| BURQ | HOSPITAL-GENERATED | ✓H |
| DIXO | REFRESH PATIENT... | ✓P |
| FERS | MENU HELP | |
| GRECO, CLARK G | NURS | 010504 |
| INGRAM, MARTHA S | NURS | 010803 |
| KAPLAN, ELVIS A | 2CCU | 020401 |
| NOBLE, ORLIN K | 2EST | 020501 |
| PARSON, CLEMENTINA | 3SOU | 031002 |
| RANDALL, VANESSA | 3SOU | 031203 |
| JACKSON, OSIO | 3WST | 031301 |

Rx

FIG. 17A

| IP CP CENSUS | 000190 | |
|--------------------|-----------|-------------|
| NAME | NS | RM/B |
| BLOOM, VALERIE S | A/BC | A/BC02 |
| BURCH, THOMAS | CAS4 | CS010B |
| DIXON, OTIS M | NOV1 | NV104B |
| FERSKY, ELVIS J | NOV2 | NV201A |
| GRECO, CLARK G | NURS | 010504 |
| INGRAM, MARTHA S | NURS | 010803 |
| KAPLAN, ELVIS A | 2CCU | 020401 |
| NOBLE, ORLIN K | 2EST | 020501 |
| PARSON, CLEMENTINA | 3SOU | 031002 |
| RANDALL, VANESSA | 3SOU | 031203 |
| JACKSON, OSIO | 3WST | 031301 |

Rx

FIG. 17B

ROW HEADERS
LOCK WHEN
SCROLLING
LEFT/RIGHT
970

CLOUMN HEADERS
LOCK WHEN
SCROLLING
UP/DOWN
973

| HEME SURVEY | | BURCH, THOMAS | ▶ |
|------------------|-----------|---------------|-----------|
| | 01 JUL 99 | 15 SEP 95 | |
| | | 06:46 | |
| WBC | 22.0 | 8.0 | |
| RBC | | 3.90 | |
| HGB | | 13.0 | |
| HCT | | 34.0 | |
| MCV(MCV) | | 89.0 | |
| MCHC(MCHC) | | 33.0 | |
| RBC DIST WIDTH (| | 14.1 | |
| PLATELET (PLTT) | | | |
| REL WBC DIFF (%) | | | |
| | | 14 SEP 95 | 08 SEP 95 |
| ◀▶ | Rx | 📄 | 📄 |
| 🔄 | | | 🌐 |
| 📄 | | | 📍 |

FIG. 18

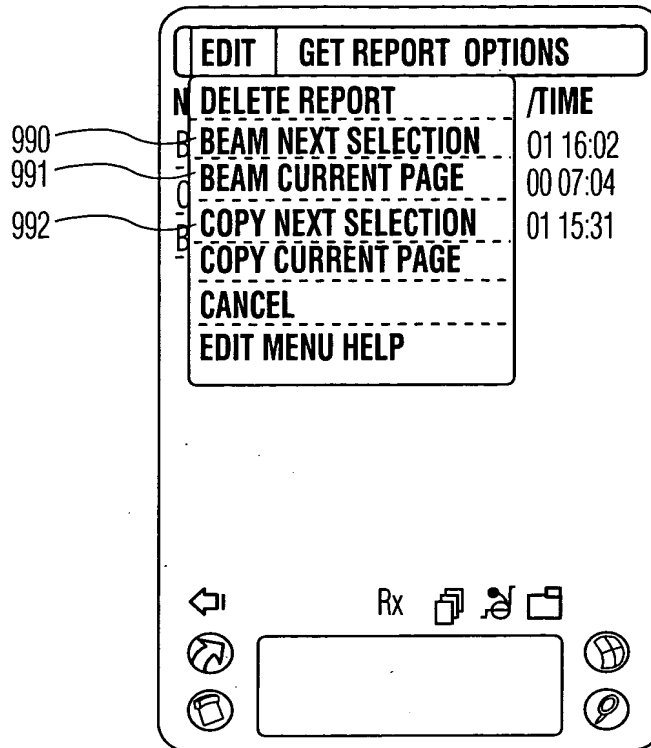

FIG. 19

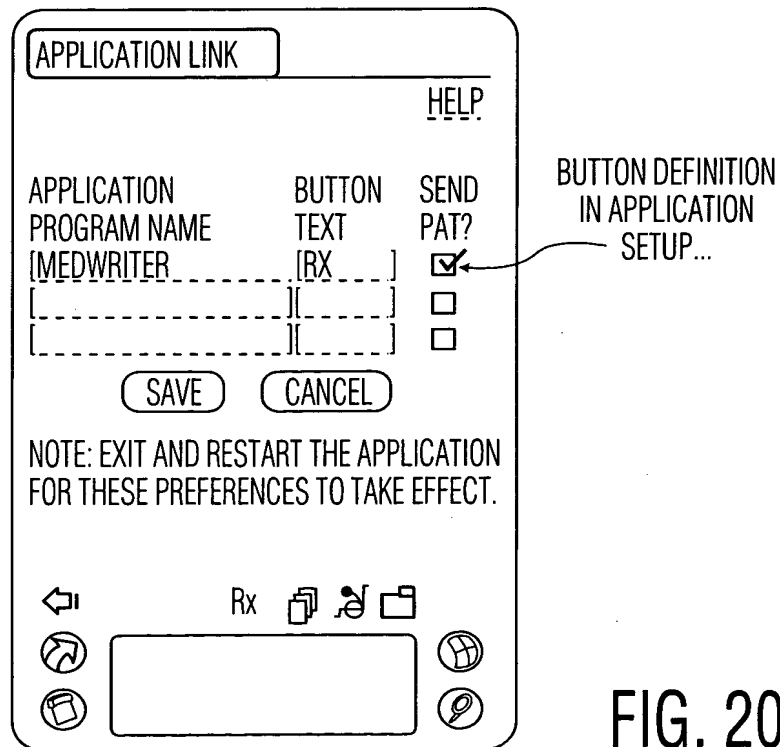

FIG. 20A

FIG. 20B